Psoriasis Body Diagrams

Chronic Plaque Psoriasis

Plaque psoriasis can affect any part of the body, but it most commonly presents in the extensor surfaces (knees and elbows), the scalp, trunk, and gluteal fold. Plaques may merge together to involve extensive areas, especially on the trunk and limbs.



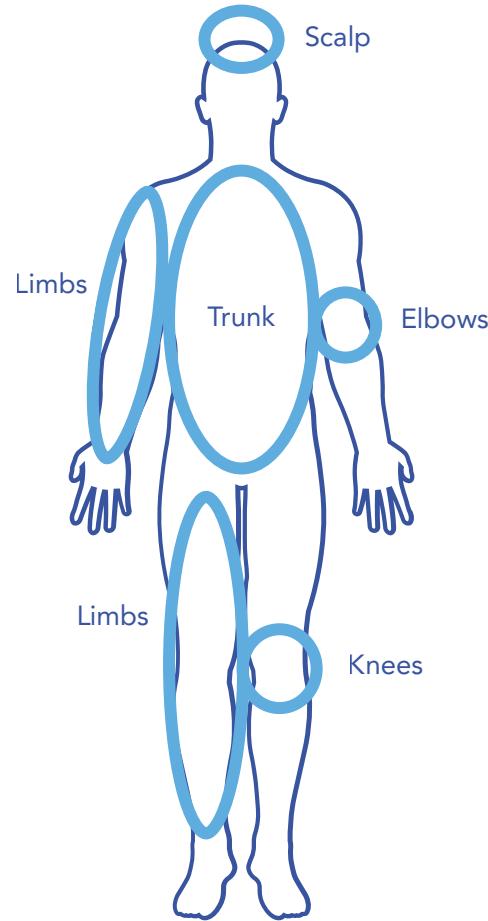

Guttate Psoriasis

Guttate psoriasis is often widespread over the trunk and limbs. Lesions that present on the face, scalp, and ears are typically faint, and short-lived.



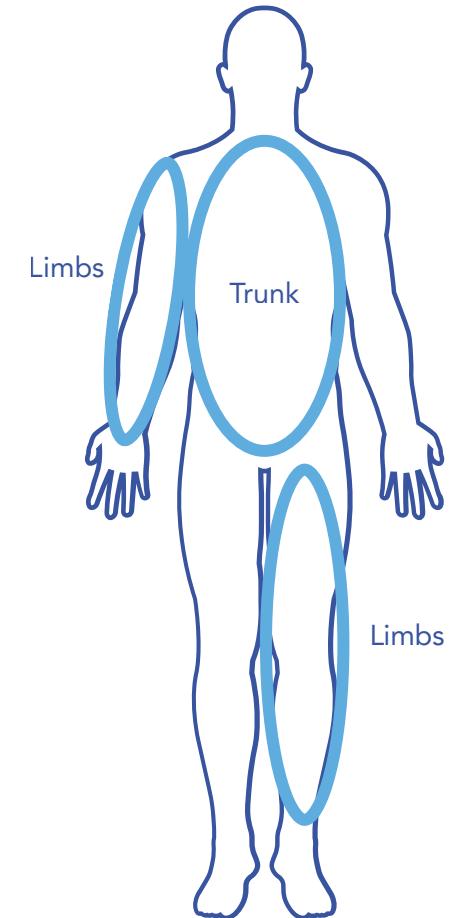

Psoriasis Body Diagrams

Inverse Psoriasis

Also known as intertriginous psoriasis or flexural psoriasis, inverse psoriasis primarily affects the parts of the body that "flex" or fold. This includes armpits, groin, under the breasts, around the genitals, and the buttocks. Inverse psoriasis includes genital psoriasis.



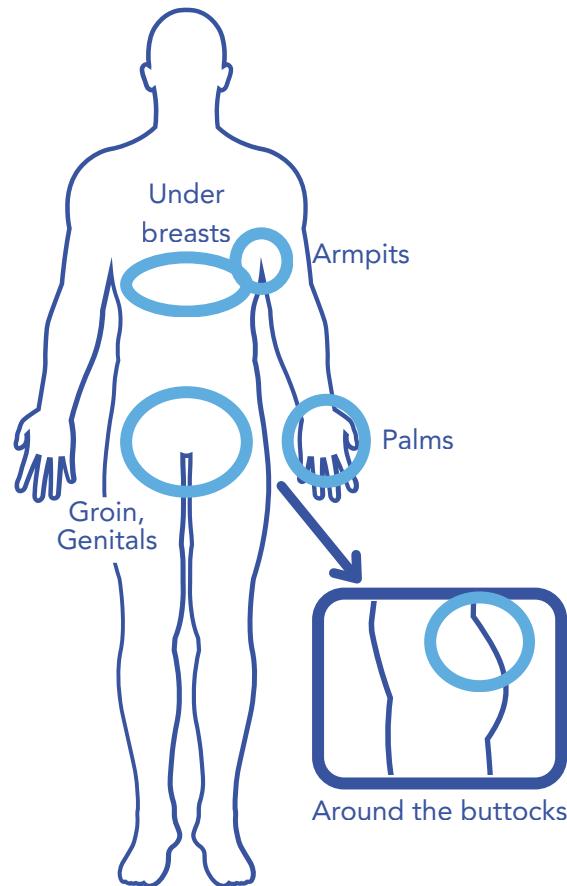

Pustular Psoriasis

Pustular psoriasis, or general pustular psoriasis (GPP), initially presents as inflammation in areas of large skinfolds. Over 2-3 hours, small pustules will erupt and eventually converge to form 'lakes' of pus - most commonly affecting the trunk, limbs, and feet.

